## MEETING ABSTRACT



**Open Access** 

# Immunohistochemical and virological features of HTLV-1-associated myosites: a study of 13 patients from West Indies and Africa

Marion Desdouits<sup>1</sup>, Olivier Cassar<sup>1</sup>, Thierry Maisonobe<sup>2</sup>, Alexandra Desrames<sup>1</sup>, Achille Aouba<sup>3</sup>, Olivier Hermine<sup>3</sup>, Jacqueline Mikol<sup>4</sup>, Marc Polivka<sup>4</sup>, Isabelle Penisson-Besnier<sup>5</sup>, Pascale Marcorelles<sup>6</sup>, Fabien Zagnoli<sup>7</sup>, Thomas Papo<sup>8</sup>, Arnaud Lacour<sup>9</sup>, Zahir Amoura<sup>2</sup>, Julien Haroche<sup>2</sup>, Patrick Chérin<sup>2</sup>, Antonio Texeira<sup>2</sup>, Anne-Sophie Morin<sup>10</sup>, Franck Mortreux<sup>11</sup>, Eric Wattel<sup>11</sup>, Michel Huerre<sup>12</sup>, Marie-Christine Cumont<sup>12</sup>, Huot Khun<sup>12</sup>, Sylviane Bassot<sup>1</sup>, Sandra Martin-Latil<sup>1</sup>, Graham Taylor<sup>13</sup>, Antoine Gessain<sup>1</sup>, Simona Ozden<sup>1</sup>, Pierre-Emmanuel Ceccaldi<sup>1,14\*</sup>

*From* 15th International Conference on Human Retroviruses: HTLV and Related Viruses Leuven and Gembloux, Belgium. 5-8 June 2011

### Background

HTLV-1 is associated with the onset of various inflammatory diseases such as HTLV-1 Associated Myelopathy / Tropical Spastic Paraparesis, uveitis, infective dermatitis or inflammatory myopathies. Here, we aimed to get new insights into the pathogenesis of HTLV-1 associated inflammatory myopathies (HAIM) by studying muscle biopsy specimens and blood samples from 13 HAIM patients.

### Results

Mean age of patients was 52.2 years. 7 patients suffered from polymyositis (PM), and 6, from inclusion body myositis (IBM). Histopathological changes were mild to moderate in most patients. Tumor necrosis factor (TNF)-alpha and myeloid dendritic cells were detected in several patients' biopsies, and Human Leukocyte Antigen (HLA)-ABC, HLA-DR, and matrix metalloproteinase (MMP-2, -9), in most of them. Perforin was frequently detected but there were no apoptotic myonuclei. By means of in situ hybridization, we detected rare HTLV-1 infected infiltrating cells in the muscle tissue of 4 patients. The virus belonged to the cosmopolitan A subtype, transcontinental subgroup. Plasma anti-HTLV-1 antibodies titers were high, but the proviral load was not elevated when compared to asymptomatic HTLV-1

\* Correspondence: pierre-emmanuel.ceccaldi@pasteur.fr

<sup>1</sup>Epidemiology and Physiopathology of Oncogenic Viruses Unit, CNRS 3015, Pasteur Institute, Paris, France

Full list of author information is available at the end of the article

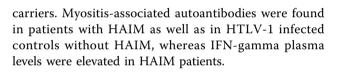

### Conclusions

We describe 13 cases of HTLV-1 associated myositis, which show the classical anatomopathologic features of idiopathic myositis, with moderate muscle inflammation and atrophy. Proviral load was not elevated, but anti-HTLV-1 antiboides titer and IFN-gamma plasma levels were raised.

#### Author details

<sup>1</sup>Epidemiology and Physiopathology of Oncogenic Viruses Unit, CNRS 3015, Pasteur Institute, Paris, France. <sup>2</sup>Pitié Salpêtrière Hospital, Paris, France. <sup>3</sup>Necker Hospital, Paris, France. <sup>4</sup>Lariboisière Hospital, Paris, France. <sup>5</sup>University Hospital Center, Angers, France. <sup>6</sup>University Hospital Center, Brest, France. <sup>7</sup>Clermont Tonnerre Army Hospital, Brest, France. <sup>8</sup>Bichat Hospital, Paris, France. <sup>9</sup>University Hospital Center, Lille, France. <sup>10</sup>Beaujon Hospital, Clichy, France. <sup>11</sup>Oncology and Biotherapies Unit, Lyon University, Lyon, France. <sup>13</sup>Faculty of Medicine, Imperial College, London, UK. <sup>14</sup>Paris 7 University, Paris, France.

Published: 6 June 2011

doi:10.1186/1742-4690-8-S1-A41 Cite this article as: Desdouits *et al.*: Immunohistochemical and virological features of HTLV-1-associated myosites: a study of 13 patients from West Indies and Africa. *Retrovirology* 2011 8(Suppl 1):A41.



© 2011 Desdouits et al; licensee BioMed Central Ltd. This is an open access article distributed under the terms of the Creative Commons Attribution License (http://creativecommons.org/licenses/by/2.0), which permits unrestricted use, distribution, and reproduction in any medium, provided the original work is properly cited.