

# RESEARCH ARTICLE

**Open Access** 

# Impact of clinical experience on type V pit pattern analysis using magnifying chromoendoscopy in early colorectal cancer: a cross-sectional interpretation test

Taku Sakamoto<sup>1\*</sup>, Takahisa Matsuda<sup>1</sup>, Takeshi Nakajima<sup>1</sup>, Yutaka Saito<sup>1</sup> and Takahiro Fujii<sup>2</sup>

# **Abstract**

**Background:** Although type V pit pattern analysis is effective in determining the invasion depth of early colorectal cancers, the clinical results may vary because findings are operator-dependent. This study aimed to assess the benefits of type V pit pattern analysis in estimating the invasion depth using magnifying chromoendoscopy compared to that with conventional colonoscopy.

**Methods:** A cross-sectional interpretation test involving 32 endoscopists with varying levels of experience performing colonoscopies was conducted. Fifty histopathologically diagnosed cases of intramucosal or submucosal cancer were selected retrospectively. The lesions were classified as superficial or deep by the endoscopists, based on magnifying chromoendoscopic and non-magnifying endoscopic images. The endoscopists were classified into 3 groups based on the number of colonoscopies performed: I (<500), II (501–5000), and III (>5000). Differences in the interpretation of invasion depth between group III and groups I and II were assessed using the Mann–Whitney U test.

**Results:** There was no significant difference in the median number of correct interpretations using non-magnifying endoscopic images among the groups. However, a significant difference (P = 0.007) was observed between the results of groups III and I when the analysis was performed using magnifying chromoendoscopic images.

**Conclusions:** When performed by less experienced endoscopists, pit pattern analysis of colonic lesions using magnifying chromoendoscopy is not a reliable modality for estimating invasion depth in early colorectal cancer.

**Keywords:** Magnifying chromoendoscopy, Early colorectal cancer, Pit pattern, Type V pit

# **Background**

Magnifying chromoendoscopy has been widely demonstrated to be effective not only in differentiating between colorectal neoplastic and non-neoplastic lesions but also in accurately diagnosing the invasion depth of early colorectal cancers [1-11]. Estimating the invasion depth of early colorectal cancer is considered crucial for making decisions about appropriate treatment protocols. There have been reports of significantly increased risk factors for lymph node metastasis of early colorectal cancers in cases

where the lesions invaded the deep submucosa (SM-d, distance from the muscularis mucosae  $\geq\!1,\!000~\mu m$ ). On the other hand, the risk of metastasis is low in the absence of lymphovascular invasion, poorly differentiated adenocarcinoma component, and budding finding [12-14]. Therefore, estimating the intramucosal or superficial submucosal (SM-s, distance from the muscularis mucosae <1000  $\mu m$ ) invasion is important to determine appropriate treatment protocols.

Proper interpretation of the type V pit pattern provides critical information for appropriate treatment of early colorectal cancer. Type V pit patterns exhibit mild irregularity ( $V_I$  mild), severe irregularity ( $V_I$  severe), and

Full list of author information is available at the end of the article



<sup>\*</sup> Correspondence: tasakamo@ncc.go.jp

<sup>&</sup>lt;sup>1</sup>Endoscopy Division, National Cancer Center Hospital, 5-1-1 Tsukiji Chuo-ku, Tokyo 104-0045, Japan

non-structured ( $V_N$ ) patterns; in Japan, lesions showing  $V_I$  severe and  $V_N$  pit patterns are associated with a high risk of deep submucosal invasion [15,16]. Previous studies have demonstrated good reproducibility in the analyses of colonic pit patterns [17,18]. However, estimating invasion depth using magnifying endoscopy is considered more operator-dependent than differentiating between neoplastic and non-neoplastic lesions. Furthermore, some variability may exist among endoscopists in the interpretation of the subcategories of type V pit patterns. Therefore, despite the demonstrated effectiveness of this technique, pit pattern analysis with magnifying endoscopy has not yet been widely accepted for the assessment of early colorectal cancers—especially in Western countries.

The primary aim of this study was to determine the added benefit of magnifying chromoendoscopy to the diagnostic accuracy of conventional colonoscopy in estimating the depth of invasion of colorectal neoplasms, using indigo carmine spraying. In addition, we attempted to assess possible differences between experienced and less experienced endoscopists in the assessment of the invasion depth of the lesions, and subcategories of type V pit patterns.

# **Methods**

# Definition of type V pit patterns

According to the classification of colonic crypts described by Kudo and Tsuruta, type V pit patterns include areas with irregular crypts (type  $V_{\rm I})$  and areas of apparent nonstructure (type  $V_{\rm N}).$  Type  $V_{\rm I}$  pit patterns are further subdivided into areas of mild irregularity (type  $V_{\rm I}$  mild) and areas of severe irregularity, which exhibit destroyed and badly damage pits (type  $V_{\rm I}$  severe). Tobaru et al. [15] defined type  $V_{\rm I}$  severe pit patterns as areas with poorly demarcated pits and with pits showing faded or unstained stromal areas (Figure 1).

# Selection of cases

In a retrospective review of the colonoscopy examination database at the National Cancer Center Hospital (December 2008 to November 2009), we selected cases of colorectal cancer on the basis of the following criteria: 1) demonstration of histologically precise diagnoses; 2) detection by magnifying chromoendoscopy using crystal violet staining; 3) endoscopically diagnosed cases of early colorectal cancer that underwent subsequent endoscopic or surgical resection; and 4) cases with good quality images, as judged by an experienced endoscopist familiar with the histopathological diagnosis of colorectal cancers. The final histopathological diagnoses of invasion depth were 30 superficial (mucosa/submucosa, <1,000  $\mu$ m) and 20 deep (submucosa,  $\geq$ 1,000  $\mu$ m) lesions. Other clinicopathological features of the selected cases are presented in Table 1.

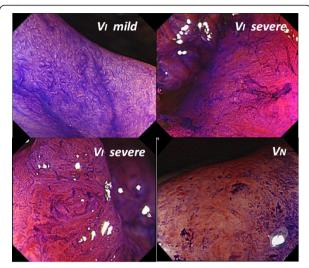

Figure 1 Type V pit patterns consist of areas with irregular pits (type  $V_I$ ) and non-structured areas (type  $V_N$ ). Type  $V_I$  severe pit patterns consist of areas with destroyed and badly damaged pits, including pits with irregular margins, narrowing, poorly demarcated boundaries, faded or unstained stromal areas, and signs of scratching.

# Selection of participants

Thirty-two Japanese endoscopists with various levels of experience at medical centers other than the National Cancer Center Hospital (where magnifying chromoendoscopy is utilized routinely for colonoscopies) participated in the study. All endoscopists were blinded to the clinical details of each case, outcome, including histopathological data and prescribed treatments. Participants were

Table 1 Clinicopathological features of the lesions selected for the study

Macroscopic type	No. (%)	
0-ls	7 (14)	
0-lla, ls + lla	19 (38)	
LST-G-MIX	9 (18)	
LST-NG-F	10 (20)	
0-lla + llc, llc + lla, llc	24 (48)	
LST-NG-PD	24 (48)	
Size of lesions (mean $\pm$ SD, mm)	$27 \pm 15$	
Invasion depth	No. (%)	
Intramucosa/submucosa, <1000 μm	30 (60)	
Submucosa, ≥1000 μm	20 (40)	
Histology		
Well diff. adenocarcinoma (W/D)	24 (48)	
Low-grade atypia	21 (42)	
High-grade atypia	4 (8)	
Moderately diff. adenocarcinoma (M/D)	1 (2)	

LST-G-MIX: laterally spreading tumors, granular, nodular mixed type; LST-NG-F: laterally spreading tumor, non-granular, flat elevated type; LST-NG-PD: laterally spreading tumor, non-granular, pseudo-depressed type.

informed about the aims of the study at the outset, and that the study included 50 cases of colorectal neoplasms with no detailed information about invasion depth.

Each participant performed 2 independent assessments of endoscopic image data for each case, using images showing the relevant area for estimating invasion depth. The first session consisted of evaluating 2–4 endoscopic still images taken by conventional colonoscopy alone, and the second session consisted of evaluating a single conventional still image showing the entire lesion supplemented by 4 additional magnifying chromoendoscopy images; the images in the second assessment were shuffled to minimize the possibility of identifying or recognizing the lesion observed in the first assessment. The endoscopists classified the lesions as superficial or deep in each session, and classified the type V pit pattern by using chromoendoscopic images in the second session. The evaluation time in each session was limited to 2 min per case.

## Data analysis

We categorized the endoscopists' level of experience into 3 groups depending on the number of colonoscopies each had performed: group I, <500 (12 endoscopists); group II, 501–5000 (10 endoscopists); and group III, >5000 (10 endoscopists). A Mann–Whitney *U* test was performed to assess the significance of differences between the depth invasion assessments of the 3 groups. We compared data from group I with that from groups II and III because the endoscopists assigned to Group III were highly experienced with colonoscopy and magnifying chromoendoscopy. Hence, Group III should be set as the reference for diagnostic ability. The kappa statistic was used to compare agreements for type V pit pattern classifications within groups.

#### **Fthics**

The subjects were identified by reviewing the endoscopic database at our division. The study was conducted in accordance with the guidelines of our institutional review board, and was approved without the need for patients' informed consent. All patients had provided written informed consent for the colonoscopy and endoscopic treatment.

# **Results and discussion**

The results of the endoscopist assessments are presented in Figure 2. For the first session (conventional colonoscopy, CCS), the number of correct interpretations of the invasion depth (median and interquartile ratio, IQR) were 32.5 (30.5–35.5) in group I, 32.5 (29–34.5) in group II, and 34 (32-36.5) in group III; no significant differences were noted between group III and the other groups. For the second session (magnifying chromoendoscopy, MCE), the number of correct interpretations was 28.5 (25-30) in group I, 33 (30-36) in group II, and 34.5 (34-36) in group III; significant differences were observed between groups III and I (P = 0.007). In both sessions, the smallest range of the number of correctly interpreted cases was observed in group III, which had the most experienced endoscopists. The kappa value for inter-observer agreement of type V<sub>I</sub> sub-classification was 0.18 in group I, 0.18 in group II, and 0.48 in group III (Table 2).

Table 3 shows the clinicopathological features of the cases with less than half the number of correct diagnoses, as determined by the experienced colonoscopists in group III. There were 4 superficial and 2 deep cancers. Regarding the histopathological findings, all cancers were well-differentiated adenocarcinoma, with 3 of the 4 superficial lesions showing high-grade atypia and one

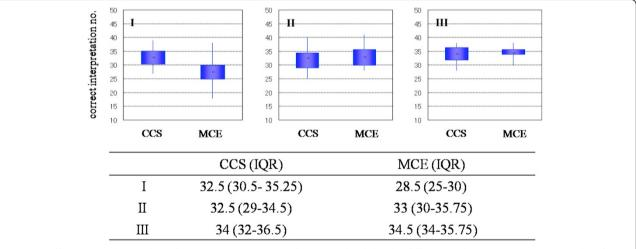

Figure 2 Differences in the number of correct interpretations of invasion depth by the different endoscopist groups (I, II, and III) for conventional colonoscopy (CCS) and magnifying chromoendoscopy (MCE).

Table 2 Inter-observer agreements for pit pattern classification within the 3 endoscopist groups

	Kappa value	Agreement evaluation		
1	0.18	Slight		
II	0.18	Slight		
III	0.48	Moderate		

showing low-grade atypia, and both deep lesions showing low-grade atypia.

To the best of our knowledge, this is the first report to compare the diagnostic ability of depth invasion in early colorectal cancers, using pit pattern analysis with magnifying chromoendoscopy, among endoscopists with varying levels of experience. In this study, the number of correct interpretations of invasion depth was lower in the second session test than in the first session test, in the inexperienced group. However, the number of correct interpretations tended to increase with experience, indicating that accurate estimation of invasion depth for early colorectal cancer using magnifying chromoendoscopy requires experience.

Regarding the efficacy of pit pattern analyses, it is important to differentiate between "differentiating neoplastic and non-neoplastic lesions" and "estimating depth invasion for neoplastic lesions" because the former is probably easier than the latter. Pit pattern analyses using magnifying chromoendoscopy enable us to accurately observe the surface histology of the lesions; some pit patterns show various degrees of type V irregularity related to the grade of atypia [1,19-26]. This is considered one factor that makes it difficult to accurately interpret type V pit patterns for inexperienced colonoscopists, and one reason magnifying chromoendoscopy has not became more widespread, despite its obvious diagnostic efficacy.

Regarding inter-observer agreements, our results showed a slight agreement in groups I and II and moderate agreement in group III. This finding indicates that magnifying chromoendoscopy for estimating the depth of early colorectal cancer might be clinically unreliable for inexperienced colonoscopists. However, the clinical value of magnifying chromoendoscopy is not only in the

estimation of invasion depth, but also in the differentiation between neoplastic and non-neoplastic lesions. Typical adenomas usually show relatively regular tubular and/or villous structures histologically, and pit patterns in these lesions are less variable. Therefore, inexperienced endoscopists can easily differentiate between neoplastic and non-neoplastic lesions using magnifying chromoendoscopy.

Regarding the standardization of diagnoses by magnifying chromoendoscopy, the classification should be linked directly with the selection of appropriate treatments. The invasion depth of early colorectal cancer is usually judged from the accumulated data of serial observations, including conventional imaging without magnification. From this perspective, Matsuda et al. [6] reported the clinical classification "Invasive/Non-invasive pattern," which includes conventional observations of lesion configuration, such as depression, large nodules, or reddened area. For differentiating between M/SM-s and SM-d lesions, interpretation using this invasive pattern showed a sensitivity of 85.6% and a specificity of 99.4% [6]. In this report, diagnostic accuracy sufficiently demonstrated the efficacy of magnifying chromoendoscopy, and the clear advantage of this classification was directly reflected in the choice of treatment: endoscopic or surgical resection. On the basis of the pit pattern classification, the invasive pattern might include some cases classified as V<sub>I</sub> severe and V<sub>N</sub> pit patterns. Therefore, it might be difficult to discriminate endoscopically between M/SM-s and SM-d cancers on the basis of magnifying chromoendoscopy results alone.

For experienced colonoscopists, magnifying chromoen-doscopy is considered a complementary tool heightening the levels of diagnostic confidence and consensus, and contributing to high diagnostic accuracy. However, we should recognize the exceptional cases in which depth invasion is difficult to diagnose using magnifying chromoendoscopy. In this study, in some cases, the number of correct diagnoses was less than half the number, as determined by the experienced group III. It is generally considered that intramucosal tumors show histologic evidence of low-grade atypia, whereas the majority of infiltrative tumors exhibit high-grade atypia. Therefore, as discussed above, lesions showing highly irregular pits are considered as cases at risk for submcuosal infiltrating cancer. The

Table 3 Difficult interpretations of cases by group III endoscopists using magnifying chromoendoscopy

•	, ,				
No. of correct interpretations	Size (mm)	Macroscopic type	Depth (µm)	Histology	Grade of atypia
1	30	llc	М	W/D	Low
1	25	lla + llc	Μ	W/D	High
1	20	lla	Μ	W/D	High
1	15	lla + llc	SM-s (300)	W/D	High
1	45	lla	SM-d (1300)	W/D	Low
2	18	Isp	SM-d (1700)	W/D	Low

M: intramucosa; SM-s: submucosa, <1000 μm; SM-d: submucosa, ≥1000 μm; W/D: well-differentiated adenocarcinoma.

possibilities of misdiagnosis on the basis of only pit pattern analysis are heightened in cases of invasive cancers with low-grade atypia or intramucosal cancers with high-grade atypia. When there is a discrepancy between the estimations of invasion depth using conventional colonoscopy and magnifying chromoendoscopy, other modalities such as "endoscopic ultrasonography," "non-lifting sign," or "narrow-band imaging" should be used in the evaluation.

There are some limitations inherent to our study. First, all evaluations were based on retrospective analyses of still images, which can differ considerably from in vivo endoscopic assessments of specific areas because the retrospective analyses exclude the possibility of direct examinations. Second, the small sample size may have introduced the possibility of beta error in the statistical interpretations of the diagnostic accuracy of magnifying chromoendoscopy in estimating invasion depth; in this study, we only evaluated the difference in diagnostic ability on the basis of colonoscopic experience. Therefore, this study may not be relevant for the evaluation of diagnostic performance of magnifying chromoendoscopy in estimating invasion depth.

# **Conclusions**

In conclusion, the results of the present study suggest that pit pattern analysis of colonic lesions with magnifying chromoendoscopy is not a reliable modality in estimating the depth of invasion by less experienced endoscopists. Thus, such diagnoses might improve with the level of experience of the endoscopist.

# Abbreviations

MCE: Magnifying chromoendoscopy; CCS: Conventional colonoscopy.

## Competing interests

The authors declare that they have no competing interests.

## Authors' contributions

Conception and design: TS. Acquisition of data: TS. Analysis and interpretation of data: TS. Manuscript writing: TS, TM, TN, YS, and TF. Critical revision of manuscript: TM, TN, YS, and TF. Final approval of manuscript: TS, TM, TN, YS, and TF. All authors read and approved the final manuscript.

# Acknowledgements

The authors wish to thank all endoscopists who participated in this study, conducted at the Kanto Ilc Workshop, Tokyo, in December 2009.

## Author details

<sup>1</sup>Endoscopy Division, National Cancer Center Hospital, 5-1-1 Tsukiji Chuo-ku, Tokyo 104-0045, Japan. <sup>2</sup>TF clinic, 4-13-11 Ginza Chuo-ku, Tokyo 104-0045, Japan

Received: 12 September 2013 Accepted: 19 May 2014 Published: 30 May 2014

# References

 Kudo S, Tamura S, Nakajima T, Yamano H, Kusaka H, Watanabe H: Diagnosis of colorectal tumorous lesions by magnifying endoscopy. Gastrointest Endosc 1996, 44:8–14.

- Togashi K, Konishi F, Ishizuka T, Sato T, Senba S, Kanazawa K: Efficacy of magnifying endoscopy in the differential diagnosis of neoplastic and non-neoplastic polyps of the large bowel. Dis Colon Rectum 1999, 42:1602–1608
- Kato S, Fujii T, Koba I, Sano Y, Fu KI, Parra-Blanco A, Tajiri H, Yoshida S, Rembacken B: Assessment of colorectal lesions using magnifying colonoscopy and mucosal dye spraying: can significant lesions be distinguished? Endoscopy 2001, 33:306–310.
- Fu Kl, Sano Y, Kato S, Fujii T, Nagashima F, Yoshino T, Okuno T, Yoshida S, Fujimori T: Chromoendoscopy using indigo carmine dye spraying with magnifying observation is the most reliable method for differential diagnosis between non-neoplastic and neoplastic colorectal lesions: a prospective study. Endoscopy 2004, 36:1089–1093.
- Fu Kl, Kato S, Sano Y, Onuma EK, Saito Y, Matsuda T, Koba I, Yoshida S, Fujii T: Staging of early colorectal cancers: magnifying colonoscopy versus endoscopic ultrasonography for estimation of depth of invasion. *Dig Dis Sci* 2008, 53:1886–1892.
- Matsuda T, Fujii T, Saito Y, Nakajima T, Uraoka T, Kobayashi N, Ikehara H, Ikematsu H, Fu KI, Emura F, Ono A, Sano Y, Shimoda T, Fujimori T: Efficacy of the invasive/non-invasive pattern by magnifying chromoendoscopy to estimate the depth of invasion of early colorectal neoplasms. Am J Gastroenterol 2008. 11:2700–2706.
- Onishi T, Tamura S, Kuratani Y, Onishi S, Yasuda N: Evaluation of the depth score of type V pit patterns in crypt orifices of colorectal neoplastic lesions. J Gastroenterol 2008, 43:291–297.
- Kobayashi Y, Kudo SE, Miyachi H, Hosoya T, Ikehara N: Clinical usefulness of pit patterns for detecting colonic lesions requiring surgical treatment. Int J Colorectal Dis 2011, 26:1531–1540.
- Matsumoto K, Nagahara A, Terai T, Ueyama H, Ritsuno H: Evaluation of new subclassification of type V(I) pit pattern for determining the depth and type of invasion of colorectal neoplasm. J Gastroenterol 2011, 46:31–38.
- Ikehara H, Saito Y, Matsuda T, Uraoka T, Murakami Y: Diagnosis of depth of invasion for early colorectal cancer using magnifying colonoscopy. J Gastroenterol Hepatol 2010, 25:905–912.
- Tanaka S, Hayashi N, Oka S, Chayama K: Endoscopic assessment of colorectal cancer with superficial or deep submucosal invasion using magnifying colonoscopy. clin Endosc 2013, 46:138–146.
- Kitajima K, Fujimori T, Fujii S, Takeda J, Ohkura Y, Kawamata H, Kumamoto T, Ishiguro S, Kato Y, Shimoda T, Iwashita A, Ajioka Y, Watanabe H, Watanabe T, Muto T, Nagasako K: Correlations between lymph node metastasis and depth of submucosal invasion in submucosal invasive colorectal carcinoma: a Japanese collaborative study. J Gastroenterol 2004, 39:534–543.
- Ueno H, Mochizuki H, Hashiguchi Y, Shimazaki H, Aida S, Hase K, Matsukama S, Kanai T, Kurihara H, Ozawa K, Yoshimura K, Bekku S: Risk factors for an adverse outcome in early invasive colorectal carcinoma. Gastroenterology 2004, 127:385–394.
- Yamamoto S, Watanabe M, Hasegawa H, Baba H, Yoshinare K, Shiraishi J, Kitajima M: The risk of lymph node metastasis in T1 colorectal carcinoma. Hepatogastroenterology 2004, 51:998–1000.
- Tobaru T, Mitsuyama K, Tsuruta O, Kawano H, Sata M: Sub-classification of type VI pit patterns in colorectal tumors: relation to the depth of tumor invasion. Int J Oncol 2008, 33:503–508.
- Kanao H, Tanaka S, Oka S, Kaneko I, Yoshida S, Arihiro K, Yoshihara M, Chayama K: Clinical significance of type V(I) pit pattern subclassification in determining the depth of invasion of colorectal neoplasms. World J Gastroenterol 2008, 14:211–217.
- Huang Q, Fukami N, Kashida H, Takeuchi T, Kogure E, Kurahashi T, Stahl E, Kimata H, Kudo SE: Interobserver and intra-observer consistency in the endoscopic assessment of colonic pit patterns. Gastrointest Endosc 2004, 60:520–526.
- Zanoni EC, Cutait R, Averbach M, de Oliveira LA, Teixeira CR, Corrêa PA, Paccos JL, Rossini GF, Câmara Lopes LH: Magnifying colonoscopy: interobserver agreement in the assessment of colonic pit patterns and its correlation with histopathological findings. Int J Colorectal Dis 2007, 22:1383–1388.
- Kudo S, Hirota S, Nakajima T, Hosobe S, Kusaka H, Kobayashi T, Himori M, Yagyuu A: Colorectal tumors and pit pattern. J Clin Pathol 1994, 47:880–885
- Axelrad AM, Fleischer DE, Geller AJ, Nguyen CC, Lewis JH, Al-Kawas FH, Avigan MI, Montgomery EA, Benjamin SB: High-resolution chromoendoscopy

- for the diagnosis of diminutive colon polyps: implications for colon cancer screening. *Gastroenterology* 1996, **110**:1253–1258.
- Kudo S, Rubio CA, Teixeira CR, Kashida H, Kogure E: Pit pattern in colorectal neoplasia: endoscopic magnifying view. Endoscopy 2001, 33:367–373.
- Konishi K, Kaneko K, Kurahashi T, Yamamoto T, Kushima M, Kanda A, Tajiri H, Mitamura K: A comparison of magnifying and nonmagnifying colonoscopy for diagnosis of colorectal polyps: a prospective study. Gastrointest Endosc 2003, 57:48–53.
- 23. Hurlstone DP, Cross SS, Adam I, Shorthouse AJ, Brown S, Sanders DS, Lobo AJ: Efficacy of high magnification chromoscopic colonoscopy for the diagnosis of neoplasia in flat and depressed lesions of the colorectum: a prospective analysis. *Gut* 2004, 53:284–290.
- Kiesslich R, Jung M, DiSario JA, Galle PR, Neurath MF: Perspectives of chromo and magnifying endoscopy: how, how much, when, and whom should we stain? J Clin Gastroenterol 2004, 38:7–13.
- Kato S, Fu KI, Sano Y, Fujii T, Saito Y, Matsuda T, Koba I, Yoshida S, Fujimori T: Magnifying colonoscopy as a non-biopsy technique for differential diagnosis of non-neoplastic and neoplastic lesions. World J Gastroenterol 2006. 12:1416–1420.
- Yamada T, Tamura S, Onishi S, Hiroi M: A comparison of magnifying chromoendoscopy versus histopathology of forceps biopsy specimen in the diagnosis of minute flat adenoma of the colon. *Dig Dis Sci* 2009, 54:2002–2008.

#### doi:10.1186/1471-230X-14-100

Cite this article as: Sakamoto *et al.*: Impact of clinical experience on type V pit pattern analysis using magnifying chromoendoscopy in early colorectal cancer: a cross-sectional interpretation test. *BMC Gastroenterology* 2014 **14**:100.

# Submit your next manuscript to BioMed Central and take full advantage of:

- Convenient online submission
- Thorough peer review
- No space constraints or color figure charges
- Immediate publication on acceptance
- Inclusion in PubMed, CAS, Scopus and Google Scholar
- Research which is freely available for redistribution

Submit your manuscript at www.biomedcentral.com/submit

