CORNEA (T YAMAGUCHI, SECTION EDITOR)



Artificial Intelligence in Corneal Diagnosis: Where Are we?

Bernardo T. Lopes 1,2,3 • Ashkan Eliasy 1 • Renato Ambrosio Jr 2,3,4

Published online: 9 July 2019 © The Author(s) 2019

Abstract

Purpose of Review In this paper, we prospectively review some artificial intelligence (AI) techniques and models used to enhance clinical decisions for patients with corneal diseases and conditions.

Recent Findings Cornea subspeciality was a pioneer in aggregating technology to clinical practice. It provided the ability to early diagnose diseases and improve treatments. Currently, we face the challenge of dealing with a tremendous amount of information from complementary multimodal imaging devices. The analysis of such data for enhancing clinical decisions is perfectly suitable for AI. While AI models are rapidly growing in various fields, some are already available and in use by clinicians, for instance to help in refractive surgery screening.

Summary AI models represent a boundless method for helping to deal with and avoid the overload of an extraordinary amount of information provided by advances in complementary diagnosis. It is currently ready to use in refractive surgery screening. The challenge is to coordinate multicentre collaborations in order to build good quality and large data collection to train and improve AI models. AI is an instrument to upturn clinical decision power with many possible applications for ophthalmologists.

Keywords Artificial intelligence · Corneal imaging · Diagnosis · Refractive surgery

Introduction

The cornea subspecialty has continuously been a pioneer on the use of technology to aid treatment and diagnosis in ophthalmic diseases. The first corneal surface characterisation dates back to the early XVII when Scheiner did his first experiments observing the image reflected on calibrated glass spheres and the cornea [1]. During the 1900s, the keratometer and the keratoscope were developed and used separately until we had the computational power to effectively combine the objective and subjective approach of both methods in the 1980s [2]. This made possible the diagnosis of early forms

This article is part of the Topical Collection on Cornea

- ☑ Bernardo T. Lopes blopes@liverpool.ac.uk
- School of Engineering, University of Liverpool, Liverpool L69 3GH, UK
- Rio de Janeiro Corneal Tomography and Biomechanics Study Group, Rio de Janeiro, Brazil
- Federal University of São Paulo, São Paulo, Brazil
- Federal University of the State of Rio de Janeiro, Rio de Janeiro, Brazil

of progressive corneal diseases even before the vision was affected. The slow advances of the last four centuries have given way to a rapid transformation. In a few decades, several new devices and technologies arouse. We can now evaluate the corneal curvature and elevation of both surfaces along with the pachymetric map [3]. It is possible to study the corneal tissue anatomy by layers, to evaluate its histology and biomechanical properties in vivo [4–8].

All these new technologies provide us with an unprecedented amount of information, which in one hand is vital to early disease detection, but on the other, its excess can disrupt sensible decision-making. Information and knowledge are not synonyms. In fact, since the 1960s, it is proposed that information overload could be a barrier to the formation of knowledge [9]. There are some strategies to deal with this information overload, but be it to keep up-to-date in the speciality or to extract meaningful information from a complementary exam, the use of machines seems to be the most efficient way of doing it [10]. Artificial neural networks, deep learning, and other machine learning (ML) techniques had become useful tools in clinician's arsenal to help to deliver the best quality of care to their patients.

One of the earliest examples of its application in corneal imaging was proposed by Maeda et al. in 1994 with the use of a classification tree combined with a linear discriminant



function to distinguish between a keratoconus and a non-keratoconic pattern [11]. Throughout the 1990s, some other techniques such as neural networks have been proposed to identify the keratoconus pattern based on corneal topography [12–14]. But the greatest push to improve disease susceptibility detection came with the first reported cases of post-Lasik ectasia [15–18]. Currently, refractive surgery screening is the most prolific field for ML development in corneal disease, yet research in other fields is growing, despite promising ML techniques are full of dangerous pitfalls. A meticulous process of developing the models should be followed in order to get reliable information from it.

Overview of ML Techniques

In brief, we will discuss some of the ML techniques most commonly used in corneal diagnosis, their benefits and limitations, and how to avoid unexceptional problems and misinterpretation inherent to it.

Artificial intelligence (AI), introduced in the 1950s and 1960s, represents algorithms that through learning and thinking ability has enabled computers to become intelligent. Learning is defined as the ability to update parameters and coefficients of an algorithm upon the availability of data. Historically, machine learning is built on three fundamental branches of symbolic learning [19], statistics [20], and neural networks [21]. These led to the development of advanced approaches that include pattern and statistical recognition (knearest neighbours, Bayesian classifiers, and Fisher's linear discriminants), symbolic learning (decision trees, logical programmes, and decision rules) and artificial neural networks (ANN) (deep learning, recurrent networks, and convolutional neural networks) [22, 23].

There are various types of machine learning and they can mainly be categorised into unsupervised (data are not labelled), supervised (data are labelled), and reinforcement learning [24]. For both supervised and unsupervised learning, if the data are continuous, it demands a regression analysis and in case of discrete data, a classification method is required. Regression analysis is a statistical method that reveals the relationships between two or more variables. An example of regression analysis can be the correlation of visual acuity improvement after a surgical intervention based on the preoperative status of the patient. On the other hand, an example of a classification problem is disease diagnosis using complementary exams' data. Reinforcement learning is a very new type of machine learning algorithms that rewards are provided for the actions taken by the machine. A good example is the software packages that learn to play computer games. It has three components that are an agent (the decision maker that functions in an environment), environment (leads to making a decision), and actions (what agent can do based on the decision made).

Artificial neural networks are designed on the concept of biological neurons. A single perceptron, that is a building block for a neural network, can be mathematically described as shown in Fig. 1. Features (individual measurable characteristic or property) from the input provide information about the problem under consideration. A randomly allocated weight will be multiplied by the input and passed into the activation function. The activation function is a simple equation that defines the output; for instance, it can be if the inputs are positive, print 1 otherwise print 0. The problem will arise when the input is zero in some cases, which would make the output zero no matter what the activation function is. Hence, to overcome this problem, scientist included a bias term into each perceptron calculations.

This process can be described mathematically using Eq. 1:

$$\sum_{i=0}^{n} w_i x_i + b \tag{1}$$

where n is the number of inputs, w is the weight of the input, x is the input, and b is the bias term. Multiple perceptrons that connect the input to the outputs are called middle layer or hidden layer. Any neural network is constructed from three layers of input, output, and hidden layer. If the number of hidden layers is more than three, it is called deep learning. Deep learning enables the network to gain a deeper understanding of the inputs and outputs. Hence, in a deep neural network, the function above is applied through multiple layers as below:

Hidden layer 1:
$$Z^{(1)} = w^0 x_i + b^0$$

Hidden layer 2: $Z^{(2)} = w^1 Z_1 + b^1$
Hidden layer 3: $Z^{(3)} = w^2 Z_2 + b^2$ (2)
Hidden layer n : $Z^{(n)} = w^{n-1} Z_{n-1} + b^{n-1}$

where Z is the output of each layer. A neural network always goes through a process, Fig. 2. The mathematical complexity of this process is out of the scope of this paper and will not be

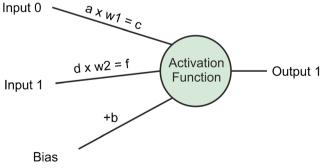

Fig. 1 A demonstration of the perceptron model that shows two inputs and a bias term that multiplied by random weights and fed into an activation function which numerically predicted the output



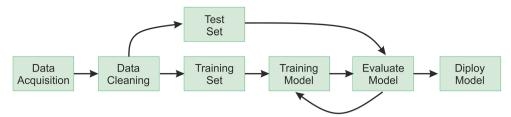

Fig. 2 Process for building a machine learning software starts with data acquisition and cleaning. Then, the dataset should be split into training and test set. This will be followed by training the model, evaluating the

results, and adjusting the parameters through an iterative process. Finally, the model can be deployed to utilise new inputs for predictions

discussed here. However, readers are encouraged to read about it at [25].

There are a few important points regarding the training of any ANN that enables supervision of AI-related projects. This include the following:

- Cleaning of input data in an organised manner
- Choosing one appropriate cross-validation method (in the order of extrapolation accuracy and computational cost from lower to higher)
- Hold-out: Splitting the data into a randomly selected training set (normally 70–90% of the data) and test set
- K-fold: Splitting the data in k folds, normally 10, separating 9 of the folds for training and 1 for testing. Repeating the process 10 times, we can get the average accuracy and its standard deviation.
- Leave-one-out: Use all data set but one case to train the data and test the accuracy in this remaining case.
 Repeating the process n times (size of the dataset) will get a robust estimation of the generalisation ability of the model.
- The normalisation of training data to achieve consistency
- Optimising the architecture of the network, pre-set parameters and selecting a suitable NN through trials and errors
- Evaluating the performance of the network through the cost function (minimising the error between predictions and expected data)

The advantage of using ANN is that the algorithm is able to deal with noisy and missed clinical data and understanding complex patterns in the data in a way that is not possible with linear and non-linear equations [26].

The problem with ANN is that they require extremely large clinical datasets for training. For achieving a globally accepted performance, these clinical data should be collected from different ethnicities. This is not always easy to obtain considering patient data is often expensive, highly regulated, and time-consuming to collect in the desired manner. On the other hand, what is going on in the network is more like a black box as it does not

provide any explanation to the clinician of why a decision has been made. Hence, abnormalities may be misd iagnosed which is a major concern. This problem can be overcome by refining the algorithm over time by comparing its decisions with the clinicians.

Other commonly used techniques that share some of the same advantages and limitations of the above-described artificial neural networks are the random forests and the support vector machines [27, 28]. The random forest uses the concept of the decision tree (DT) models. In these models, a flowchart-like structure is built. In each node, there is a test using one of the independent variables that will split the data in two mutual subgroups (bran ches). This process is repeated several times until the final decision of class assignment (leaves) is reached.

The random forest combine several trees. Each DT in this method is built based on a random subset of the data that is generated by a bootstrap resampling technique and for each split, the best variable is chosen from a subset composed of a pre-defined number of randomly selected variables. Accordingly, to its final decision, each tree gets a "vote" and the mode is used in classification problems while the mean is used in regression. Figure 3 exemplifies this process. Some advantages of the method are that it can model nonlinear class boundaries and can give variable importance. On the downside, it is a slow method and it is hard to get insights into the decision rules.

In support vector machine (SVM), a previously classified dataset (supervised learning) is used to train the model. The algorithm will search for an *n*-dimensional hyperplane able to separate the group with the largest margin. In many cases, in ophthalmology, a linear solution (two-dimensional) is not possible, so finding the solution in a higher dimensional space is needed as observed in Fig. 4. The SVM looks for this solutions with a relatively less computational cost using the kernel trick. The kernel trick is a function used to obtain nonlinear variants of a selected algorithm with an ability to be casted in dot products' formation [29]. However, choosing a suitable kernel is rather easy and an inappropriate kernel could lead to overfitting [30].

The applications of these methods will be discussed below in clinical scenarios.



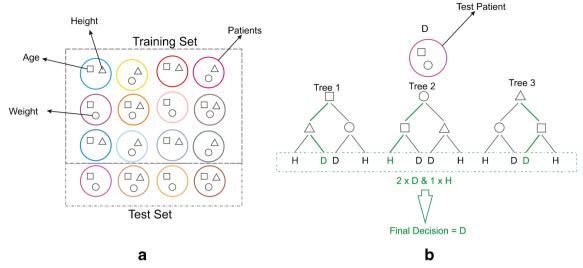

Fig. 3 Example of a random forest model. **a** The patients included in the train and test sets, for exemplification purposes, different characteristics of height, age, and weight are graphically expressed with geometrical shapes (triangle, square, and circle, respectively). **b** A very simple

random forest model composed of 3 trees trained with the three characteristics to separate healthy (H) and diseased (D) and the classification path (in green) of a new patient

Keratoconus Diagnosis and Refractive Surgery Screening

The progressive character of the ecstatic corneal disease has always stimulated the search for a means of early diagnosis. With the introduction of corneal cross-linking, the disease progression could be halted, and with an accurate early diagnosis of the disease, the vision of patients could be preserved. But the increasing number of refractive surgeries and the report of iatrogenic keratectasia in cases without anterior surface alterations pushed the need to screen for susceptible cases [31]. It means to identify those cases that could experience a biomechanical failure after the procedure even before any mild alteration is present in the anterior corneal surface. To accomplish this task, a series of methods including risk scores, linear models, and more recently artificial intelligence models have been proposed with a progressive accuracy increase evaluating data from different devices [32, 33...]. Data from 4 different tomographers were analysed with 4 different artificial intelligence techniques and it made possible the identification of these very early forms of the disease with high accuracy [33••, 34–36].

The pentacam random forest index (PRFI) is a random forest model built using data from the tomographer Pentacam HR (Oculus, Wetzlar, Germany). It was the only model trained with the preoperative exam of patients that have developed ectasia. It was trained using a large data set of patients from 3 different continents to better assess the patient's normal variability. While the index already available on the device (BAD-D) presented 55.3% of sensitivity, the PRFI was able to correctly identify 80% of the cases. In the external validation set, 85% of accuracy was found in detecting the normal topographic eye of very asymmetric cases (VAE-NT) maintaining specificity of 96.6% [33••].

A single decision tree method was proposed based on the data of a different tomographer, the Galilei Dual Scheimpflug Analyzer (Ziemer Ophthalmic Systems AG, Port, Switzerland). This index held sensitivity of 90% with specificity of 86% to detect the early forms [34]. Analysing the data from the tomographer Sirius (CSO, Firenze, Italy), the

Fig. 4 a Linear separable data with good margins. b Linearly impossible to separate data (2 dimensions) c Separation obtained with a hyperplane in a higher dimensional space (3 Dimensions)

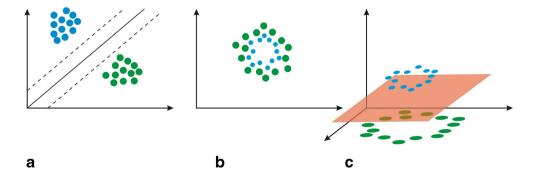



identification of cases with first signs of the disease (a stage slightly later than the VAE-NT) using an SVM model presented sensitivity of 92% with 97.7% of specificity [35]. Discriminant linear models were also successfully used to analyse the Orbscan II data (Technolas, Munich, Germany) with 92% and 96% of sensitivity and specificity, respectively, in a first validation set [36] and 70.8% and 98.1% of sensitivity and specificity, respectively, in a different ethnical background population [37].

The in vivo assessment of corneal biomechanics also provided a torrent of new and hard to interpret information. Neural networks have been used to evaluate the waveform signal of the Ocular Response Analyzer (Reichert Ophthalmic Instruments, Buffalo, USA) and resulted in high accuracy on the study validation sample composed of early forms of keratoconus (AUC 0.978) [38]. However, these results had not been validated in independent samples. The data from the other commercially available device the Corvis ST (Oculus Optikgeräte GmbH, Wetzlar, Germany) has also been analysed individually with logistic regression and high accuracy was found in keratoconus detection with 98.8% of the cases correctly classified [39]. The relatively low accuracy in detecting initial cases for the device used independently was overcome with the integration with tomographic data using AI. The random forest model named the tomography and biomechanical index (TBI) achieved 90.3% of sensitivity in detecting the VAE-NT with 96% of specificity [40••]. The tomographic and biomechanical combined parameter showed to be superior to both methods used alone [41].

One of the main advantages of the AI-derived models is their ability to eliminate the gap between research and clinical application, by providing a simple output parameter that can be directly used as a risk profiling tool. Different corneal imaging devices (tomographers and biomechanical analysers) have already implemented on its software these AI-based indices and made them available in daily clinical practice as objective screening parameters.

In Vivo Corneal Morphology Exams

The in vivo corneal morphology evaluation has also benefitted from the AI models. Neural networks have been used to automatically identify the healthy corneal layers on the confocal microscopy exam with significant improvement over the previous methods and eliminating the need of the image processing step of binarization, which is cumbersome and can often lead to information loss [42]. Evaluating the ultra-high-resolution OCT images with convolutional neural networks, it was also possible to precisely identify the corneal layers in keratoconic eyes. In these cases, a non-uniform thickness was observed in at least one layer, and this result was also proposed to be used for diagnosis [43, 44].

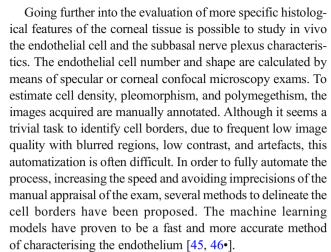

The corneal subbasal nerve plexus is composed of short nerve fibres that can be noninvasively studied with confocal microscopy. It has gained a special interest in evaluating diabetic sensorimotor polyneuropathy (DSPN), a common long-term complication of the disease affecting up to 50% of the patients [47]. The promising results in identifying the DSPN in cross-sectional studies face considerable difficulties in longitudinal evaluation since the images are manually analysed in an imprecise and time-consuming process [48]. This gap was filled with the introduction of neural network and random forest models to fully automate the nerve segmentation and morphology study, allowing the development of an objective and precise method to early characterise the disease [49•, 50].

Hyphae detection in corneal fungal infections and even the image segmentation of corneal ulcers, difficult tasks for subjective characterisation, have also had their accuracies improved with the aid of artificial intelligence models [51, 52].

Corneal Surgery

Another growing field where machine learning techniques are being used is corneal surgery. Automated objective quantification of haze and the demarcation line post-cross-linking surgery is achieved with a support vector machine model. This method provides the clinician's haze statistics along with visual demarcation on the OCT images of the shape and location of haze and the demarcation line [53, 54•].

In corneal posterior lamellar transplant surgery, graft detachment is one of the main complications, especially during the initial part of the learning curve [55]. Intraoperative corneal OCT can be used to evaluate the fluid in the graft-host interface [56]. The identification of a larger residual interface fluid volume by the automated graph searching approach is associated with early graft dislocation [57]. On the postoperative period, the graft dislocation can also be objectively quantified using a convolutional neural network [58].



Current Limitations and Future Perspectives

AI techniques have already shown its value for enhancing clinical decisions for patients with corneal conditions, and its application keeps growing. However, there are some considerations and important limitations that preclude an even more spread use of it. One big limitation of deep learning is that it requires large training sets, on the order of tens of thousands to be accurately trained and to be possible to generalise the results. The very large datasets are also required to accurately deal with the high amount of noise derived from biological data. Successfully trained deep neural networks to classify retinal funduscopic images utilised a dataset of more than the 100,000 images [59, 60].

In corneal imagining, there are a few hurdles to build a very large dataset making it an extremely hard task, if not impossible. The high cost of devices such as the tomographers makes their availability relatively lower than the retinographers. The technical challenges to acquire images with devices such as the confocal microscope, that requires highly trained operators, is also a challenge. Another limitation is the differences between devices, even those that use the same technology. For instance, with Scheimpflug imaging, the scans obtained from the same patients with different devices are not easily interchangeable, which restricts the datasets to usually a single device type. One change in this scenario is the clever adaptations for smartphone cameras that allow self-imaging of the cornea and the anterior segment, and even high-quality imaging at a sub-cellular resolution [61, 62]. With the relative low cost and wide spread of these portable devices, a bigger dataset of corneal imaging are more likely to be acquired and the AI applications are numerous with a high potential to promote healthcare in remote areas [63].

With big datasets, there is also the need of high computational power to evaluate the features in a reasonable time which compels the participation of big high tech companies to make them possible to be applied in real life. AI models also need to be continuously trained and exposed to new data to be able to identify more subtle variations of the patterns and normal ethnical differences. Considering patient data confidentialities, an efficient data sharing system under strict privacy rules needs to be implemented to facilitate AI advancements.

The participation of high tech companies to provide the computational power needed, multicentric collaborations to gather big datasets along with efficient data sharing systems to constantly train the models is a vital step to improve the accuracy of AI models applied to medicine in general and also corneal diseases.

Conclusion

In conclusion, machines have been used to augment the clinical ability of ophthalmologies, either to reveal characteristics

initially imperceptible to our senses in the typical clinical exam or to aid in the interpretation of the amount of information that they itself produce. AI models diagnostic indices are already available and widely used by clinicians in refractive surgery screening, and several other application are under fast development.

Compliance with Ethical Standards

Conflict of Interest Ashkan Eliasy declares no potential conflicts of interest. Bernardo T. Lopes has received research funding from OCULUS Optikgeräte GmbH. Renato Ambrosio Jr. is a consultant for Oculus and Alcon.

Human and Animal Rights and Informed Consent This article does not contain any studies with human or animal subjects performed by any of the authors.

Open Access This article is distributed under the terms of the Creative Commons Attribution 4.0 International License (http://creativecommons.org/licenses/by/4.0/), which permits unrestricted use, distribution, and reproduction in any medium, provided you give appropriate credit to the original author(s) and the source, provide a link to the Creative Commons license, and indicate if changes were made.

References

Papers of particular interest, published recently, have been highlighted as:

- Of importance
- Of major importance
- Daxecker F. Christoph Scheiner's eye studies. In: Henkes HE, editor. History of Ophthalmology 5: Sub auspiciis Academiae Ophthalmologicae Internationalis. Dordrecht: Springer Netherlands; 1993. p. 27–35.
- Belin MW, Khachikian SS. An introduction to understanding elevation-based topography: how elevation data are displayed - a review. Clin Exp Ophthalmol. 2009;37(1):14–29.
- 3. Liu Z, Huang AJ, Pflugfelder SC. Evaluation of corneal thickness and topography in normal eyes using the Orbscan corneal topography system. Br J Ophthalmol. 1999;83(7):774–8.
- Reinstein DZ, Gobbe M, Archer TJ, Silverman RH, Coleman J. Epithelial thickness in the normal cornea: three-dimensional display with Artemis very high-frequency digital ultrasound. J Refract Surg. 2008;24(6):571–81.
- Jalbert I, et al. In vivo confocal microscopy of the human cornea. Br J Ophthalmol. 2003;87(2):225–36.
- Luce DA. Determining in vivo biomechanical properties of the cornea with an ocular response analyzer. J Cataract Refract Surg. 2005;31(1):156–62.
- Valbon BF, Ambrósio R Jr, Fontes BM, Luz A, Roberts CJ, Alves MR. Ocular biomechanical metrics by CorVis ST in healthy Brazilian patients. J Refract Surg. 2014;30(7):468–73.
- Eliasy A, Chen KJ, Vinciguerra R, Lopes BT, Abass A, Vinciguerra P, et al. Determination of corneal biomechanical behavior in-vivo for healthy eyes using CorVis ST tonometry: stress-strain index. Front Bioeng Biotechnol. 2019;7.



- Gross BM. The managing of organizations: the administrative struggle. New York: Free Press; 1964. p. 1964.
- Smith R. Strategies for coping with information overload. BMJ. 2010;341:c7126.
- Maeda N, Klyce SD, Smolek MK, Thompson HW. Automated keratoconus screening with corneal topography analysis. Invest Ophthalmol Vis Sci. 1994;35(6):2749–57.
- Maeda N, Klyce SD, Smolek MK. Neural network classification of corneal topography. Preliminary demonstration. Invest Ophthalmol Vis Sci. 1995;36(7):1327–35.
- Smolek MK, Klyce SD. Current keratoconus detection methods compared with a neural network approach. Invest Ophthalmol Vis Sci. 1997;38(11):2290–9.
- Kalin NS, et al. Automated topographic screening for keratoconus in refractive surgery candidates. CLAO J. 1996;22(3):164–7.
- Smolek MK, Klyce SD. Screening of prior refractive surgery by a wavelet-based neural network. J Cataract Refract Surg. 2001;27(12):1926–31.
- Hafezi F, Kanellopoulos J, Wiltfang R, Seiler T. Corneal collagen crosslinking with riboflavin and ultraviolet A to treat induced keratectasia after laser in situ keratomileusis. J Cataract Refract Surg. 2007;33(12):2035–40.
- Seiler T, Koufala K, Richter G. Iatrogenic keratectasia after laser in situ keratomileusis. J Refract Surg. 1998;14(3):312–7.
- Seiler T, Quurke AW. Iatrogenic keratectasia after LASIK in a case of forme fruste keratoconus. J Cataract Refract Surg. 1998;24(7): 1007–9.
- 19. Hunt EB, Marin J, Stone PJ. Experiments in induction. 1966.
- 20. Nilsson, N.J., Learning machines, 1965.
- Rosenblatt F. Principles of neurodynamics. Perceptrons and the theory of brain mechanisms. 1961. CORNELL AERONAUTICAL LAB INC BUFFALO NY.
- Mitchie D, Spiegelhalter DJ, Taylor CC. Machine learning, neural and statistical classification. 1994.
- Schmidhuber J. Deep learning in neural networks: an overview. Neural Netw. 2015;61:85–117.
- Ayodele TO. Types of machine learning algorithms, in New advances in machine learning: IntechOpen; 2010.
- Priddy KL, Keller PE. Artificial neural networks: an introduction, vol. 68: SPIE press; 2005.
- Livingstone DJ, Manallack DT, Tetko IV. Data modelling with neural networks: advantages and limitations. J Comput Aided Mol Des. 1997:11(2):135–42.
- Segal MR. Machine learning benchmarks and random forest regression. UCSF: Center for Bioinformatics and Molecular Biostatistics, 2004. Retrieved from https://escholarship.org/uc/item/35x3v9t4.
- Scholkopf B, Smola AJ. Learning with kernels: support vector machines, regularization, optimization, and beyond. Cambridge: MIT press; 2001.
- Schölkopf B, Burges CJ, Smola AJ. Advances in kernel methods: support vector learning. Cambridge: MIT press; 1999.
- Liu Y, Liao S. Preventing over-fitting of cross-validation with kernel stability. Berlin, Heidelberg: Springer Berlin Heidelberg; 2014.
- Ambrosio R Jr, Randleman JB. Screening for ectasia risk: what are
 we screening for and how should we screen for it? J Refract Surg.
 2013:29(4):230-2.
- Chan C, Saad A, Randleman JB, Harissi-Dagher M, Chua D, Qazi M, et al. Analysis of cases and accuracy of 3 risk scoring systems in predicting ectasia after laser in situ keratomileusis. J Cataract Refract Surg. 2018;44(8):979–92.
- 33.•• Lopes BT, et al. Enhanced tomographic assessment to detect corneal ectasia based on artificial intelligence. Am J Ophthalmol. 2018;195:223–32 In this paper, some artificial intelligence models were developed based on a multicentre dataset to improve preoperative screening for refractive surgery.

- Smadja D, Touboul D, Cohen A, Doveh E, Santhiago MR, Mello GR, et al. Detection of subclinical keratoconus using an automated decision tree classification. Am J Ophthalmol. 2013;156(2):237– 246 e1.
- Arbelaez MC, Versaci F, Vestri G, Barboni P, Savini G. Use of a support vector machine for keratoconus and subclinical keratoconus detection by topographic and tomographic data. Ophthalmology. 2012;119(11):2231–8.
- Saad A, Gatinel D, Barbara A. Validation of a new scoring system for the detection of early forme of keratoconus. Int J Keratoconus Ectatic Corneal Dis. 2012;1:100–8.
- Chan C, Ang M, Saad A, Chua D, Mejia M, Lim L, et al. Validation of an objective scoring system for forme fruste keratoconus detection and post-LASIK ectasia risk assessment in Asian eyes. Cornea. 2015;34(9):996–1004.
- Ventura BV, Machado AP, Ambrósio R Jr, Ribeiro G, Araújo LN, Luz A, et al. Analysis of waveform-derived ORA parameters in early forms of keratoconus and normal corneas. J Refract Surg. 2013;29(9):637–43.
- Vinciguerra R, Ambrósio R Jr, Elsheikh A, Roberts CJ, Lopes B, Morenghi E, et al. Detection of keratoconus with a new biomechanical index. J Refract Surg. 2016;32(12):803–10.
- 40.•• Ambrosio R Jr, et al. Integration of Scheimpflug-based corneal tomography and biomechanical assessments for enhancing ectasia detection. J Refract Surg. 2017;33(7):434–43 This publication enlightens the role of AI on the multimodal preoperative screening for refractive surgery combining data from different devices.
- Ferreira-Mendes J, Lopes BT, Faria-Correia F, Salomão MQ, Rodrigues-Barros S, Ambrósio R Jr. Enhanced ectasia detection using corneal tomography and biomechanics. Am J Ophthalmol. 2019;197:7–16.
- Ruggeri A, Pajaro S. Automatic recognition of cell layers in corneal confocal microscopy images. Comput Methods Prog Biomed. 2002;68(1):25–35.
- Dos Santos VA, et al. CorneaNet: fast segmentation of cornea OCT scans of healthy and keratoconic eyes using deep learning. Biomed Opt Express. 2019;10(2):622–41.
- Sudharshan Mathai, T., K. Lathrop, and J. Galeotti Learning to segment corneal tissue interfaces in OCT images. arXiv e-prints, 2018.
- Kolluru C et al. Machine learning for segmenting cells in corneal endothelium images. SPIE Medical Imaging. Vol. 10950. 2019:
- 46.• Nurzynska K. Deep learning as a tool for automatic segmentation of corneal endothelium images. Symmetry. 2018. 10(3). The conventional methods of automatic endothelial cell characterisation were outperformed by a convolution neural network model.
- 47. Tesfaye S, Vileikyte L, Rayman G, Sindrup SH, Perkins BA, Baconja M, et al. Painful diabetic peripheral neuropathy: consensus recommendations on diagnosis, assessment and management. Diabetes Metab Res Rev. 2011;27(7):629–38.
- 48. Dehghani C, Pritchard N, Edwards K, Vagenas D, Russell AW, Malik RA, et al. Morphometric stability of the corneal subbasal nerve plexus in healthy individuals: a 3-year longitudinal study using corneal confocal microscopy. Invest Ophthalmol Vis Sci. 2014;55(5):3195–9.
- 49.• Al-Fahdawi S, et al. A fully automatic nerve segmentation and morphometric parameter quantification system for early diagnosis of diabetic neuropathy in corneal images. Comput Methods Programs Biomed. 2016;135:151-66 This publication highlights the use of AI to automate the evaluation of corneal confocal microscopy images to non-invasively assess an important complication of diabetes.
- Chen X, Graham J, Dabbah MA, Petropoulos IN, Tavakoli M, Malik RA. An automatic tool for quantification of nerve fibers in



- corneal confocal microscopy images. IEEE Trans Biomed Eng. 2017;64(4):786–94.
- Wu X, Qiu Q, Liu Z, Zhao Y, Zhang B, Zhang Y, et al. Hyphae detection in fungal keratitis images with adaptive robust binary pattern. IEEE Access. 2018;6:13449–60.
- Deng L et al. Automatic segmentation of corneal ulcer area based on ocular staining images. SPIE Medical Imaging. Vol. 10578. 2018: SPIE.
- Dhaini AR, Chokr M, el-Oud SM, Fattah MA, Awwad S. Automated detection and measurement of corneal haze and demarcation line in spectral-domain optical coherence tomography images. IEEE Access. 2018;6:3977–91.
- 54.• Awwad ST, Fattah MA, Shokr M, Dhaini AR. Automated detection of the stromal demarcation line using optical coherence tomography in keratoconus eyes after corneal cross-linking. Am J Ophthalmol. 2019;199:177–83 In this publication, a new ultrafast software to detect the demarcation line after cross-linking is able to optimise and standardise the indicator for treatment success.
- Pereira NC, Gomes JÁP, Moriyama AS, Chaves LF, Forseto AS. Descemet membrane endothelial keratoplasty outcomes during the initial learning curve of comea fellows. Cornea. 2019;38:806–11.
- Xu D, Dupps WJ Jr, Srivastava SK, Ehlers JP. Automated volumetric analysis of interface fluid in descemet stripping automated endothelial keratoplasty using intraoperative optical coherence tomography. Invest Ophthalmol Vis Sci. 2014;55(9):5610–5.
- Hallahan KM, Cost B, Goshe JM, Dupps WJ Jr, Srivastava SK, Ehlers JP. Intraoperative interface fluid dynamics and clinical outcomes for intraoperative optical coherence tomography-assisted

- Descemet stripping automated endothelial keratoplasty from the PIONEER study. Am J Ophthalmol. 2017;173:16–22.
- Treder M, et al. Using deep learning in automated detection of graft detachment in Descemet membrane endothelial keratoplasty: a pilot study. Cornea. 2019;38(2):157–61.
- Gulshan V, Peng L, Coram M, Stumpe MC, Wu D, Narayanaswamy A, et al. Development and validation of a deep learning algorithm for detection of diabetic retinopathy in retinal fundus photographs. JAMA. 2016;316(22):2402–10.
- Tufail A, Rudisill C, Egan C, Kapetanakis VV, Salas-Vega S, Owen CG, et al. Automated diabetic retinopathy image assessment software: diagnostic accuracy and cost-effectiveness compared with human graders. Ophthalmology. 2017;124(3):343–51.
- Kaya A. Ophthoselfie: detailed self-imaging of cornea and anterior segment by smartphone. Turk J Ophthalmol. 2017;47(3):130–2.
- Toslak D, Thapa D, Erol MK, Chen Y, Yao X. Smartphone-based imaging of the corneal endothelium at sub-cellular resolution. J Mod Opt. 2017;64(12):1229–32.
- Rono HK, Bastawrous A, Macleod D, Wanjala E, di Tanna GL, Weiss HA, et al. Smartphone-based screening for visual impairment in Kenyan school children: a cluster randomised controlled trial. Lancet Glob Health. 2018;6(8):e924–32.

Publisher's Note Springer Nature remains neutral with regard to jurisdictional claims in published maps and institutional affiliations.

