ERRATUM



Erratum to: TERT Promoter Mutation and Telomere Length in Salivary Gland Tumors

Heejin Kim^{1,2} • Dongbin Ahn¹ • Jin Ho Sohn¹ • Yong-Hee Kim³ • Jae-Ho Lee⁴ • Hyunsu Lee⁴

Published online: 4 September 2017 © Arányi Lajos Foundation 2017

Erratum to: Pathol Oncol Res https://doi.org/10.1007/s12253-017-0275-6

The original version of this article unfortunately contained an error in Fig. 1 and omitted acknowledgment section.

In Fig. 1, b and c box plots were erroneously inserted. The corrected Fig. 1 is shown below.

The omitted acknowledgment section is given below.

This research was supported by the Keimyung University Research Grant of 2016.

The online version of the original article can be found at https://doi.org/ 10.1007/s12253-017-0275-6

Hyunsu Lee neuroana@dsmc.or.kr

> Heejin Kim heejin0520@daum.net

Dongbin Ahn godlikeu@naver.com

Jin Ho Sohn entgodlikeu@gmail.com

Yong-Hee Kim tolerance@knu.ac.kr

Jae-Ho Lee anato82@dsmc.or.kr

- ¹ Department of Otolaryngology–Head and Neck Surgery, Kyungpook National University, Daegu, Republic of Korea
- ² Department of Otorhinolaryngology-Head and Neck Surgery, Hallym University, Dongtan Sacred Heart Hospital, Hwaseong, Republic of Korea
- ³ Department of Microbiology, Kyungpook National University School of Medicine, Daegu, Republic of Korea
- ⁴ Department of Anatomy, Keimyung University School of Medicine, 1095, Dalgubeol-daero, Dalseo-gu, Daegu, Republic of Korea

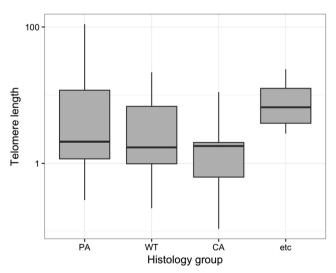

Fig. 1 Box plot of the telomere length for each histology group. The vertical line extends from the smallest non-outlier to the largest nonoutlier. The box was drawn from 25 to 75 percentiles. The thick horizontal line in the box means the median of the data. PA, pleomorphic adenoma; WT, Warthin tumor; CA, carcinoma; etc., another benign tumor