**TEST YOURSELF: QUESTION** 



## Worsening right hip pain

Jafar A. Hussain<sup>1</sup> · Sayed Ali<sup>1</sup> · Nicholas Montecalvo<sup>1</sup> · Joseph N. Panaro<sup>1</sup> · Omer A. Awan<sup>2</sup>

Published online: 31 October 2018 © ISS 2018

A 29 year old Caucasian female with a history of intravenous drug use presents with one week of worsening right hip and back pain, subjective fevers, chills, and lower back pain. Magnetic Resonance (MR) of the bilateral hips was performed (Fig. 1).

The diagnosis can be found at https://doi.org/10.1007/s00256-018-3102-6

Jafar A. Hussain jafar.hussain@tuhs.temple.edu

<sup>&</sup>lt;sup>1</sup> Department of Radiology, Temple University Hospital, 3401 North Broad Street, Philadelphia, PA 19140, USA

<sup>&</sup>lt;sup>2</sup> Department of Radiology, University of Maryland Medical Center, 22 South Greene Street, Baltimore, MD 21201, USA

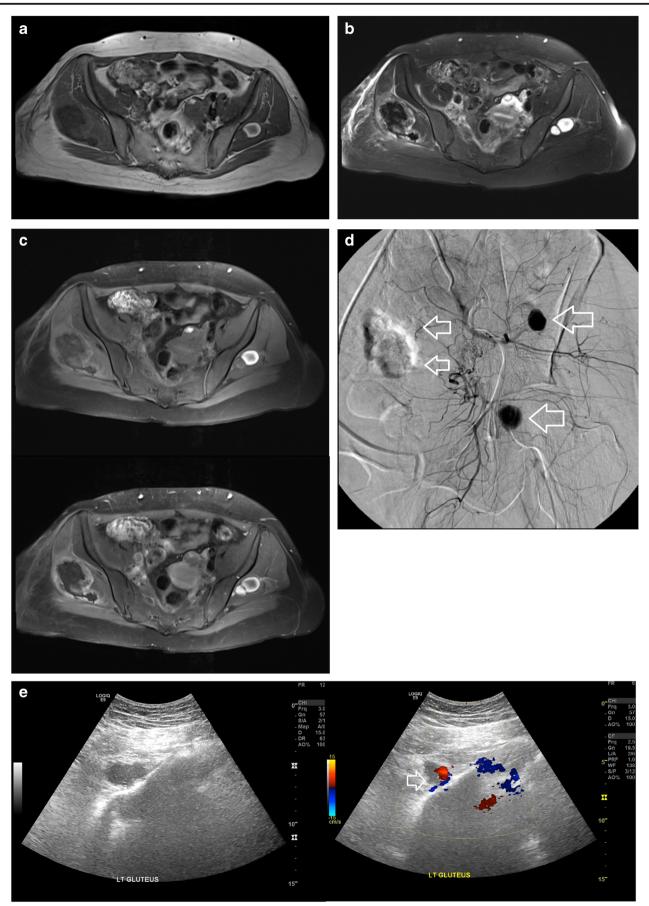

◄ Fig. 1 a: Axial T1 weighted MR image of the bilateral hips. b: Axial T2 weighted MR image of the bilateral hips. c: Axial T1 fat-suppressed precontrast and post-contrast MR image of the bilateral hips. d: Digital Subtraction Angiography of the Left Gluteal Arteries performed 1 day after the MRI. e: Contemporaneous sagittal greyscale and corresponding color Doppler ultrasound images of the left buttock

## Compliance with ethical standards

**Conflict of interest** The authors declare that they have no conflict of interest.