



Chest wall mass in a 15 year old female patient

Michael Khoo¹ · Ian Pressney¹ · Rikin Hargunani¹ · John Skinner² · Asif Saifuddin¹

Published online: 6 April 2018
© ISS 2018

History

Fifteen year old with painless left chest wall mass of 3 year history, investigated by a chest radiograph (Fig. 1) and MRI (Fig. 2a–d).

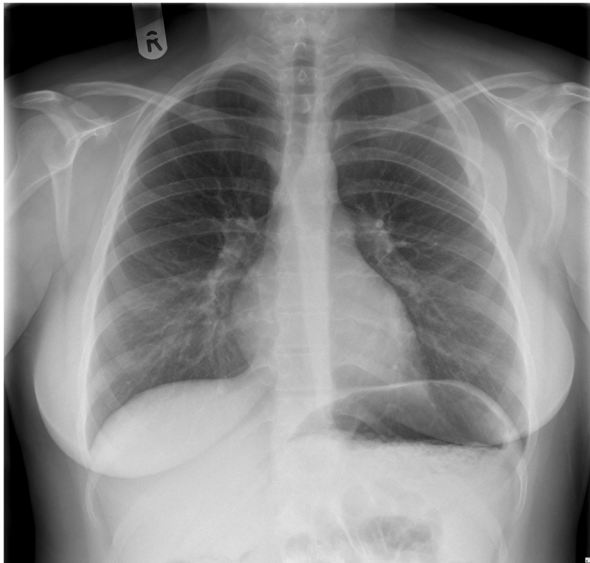

Fig. 1 PA chest radiograph

The diagnosis can be found at <https://doi.org/10.1007/s00256-018-2938-0>

✉ Michael Khoo
michael.khoo@moh.nhs.uk

¹ Department of Radiology, Royal National Orthopaedic Hospital, Stanmore, UK

² Department of Orthopaedic Surgery, Royal National Orthopaedic Hospital, Stanmore, UK

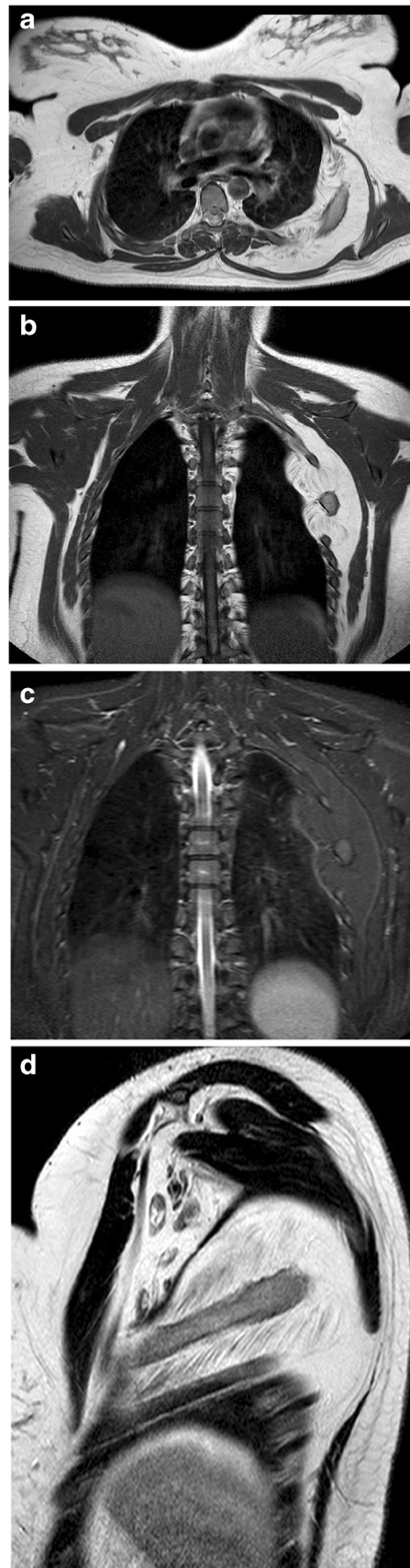

Fig. 2 MRI of thorax; **a** axial proton density; **b** coronal T1-weighted; **c** coronal short tau inversion recovery (STIR); **d** sagittal T2-weighted

Compliance with ethical standards

Conflict of interest The authors declare that they have no conflict of interest.