



Correction to: Differential diagnosis of sinonasal extranodal NK/T cell lymphoma and diffuse large B cell lymphoma on MRI

Yun Chen^{1,2} · Xinyan Wang¹ · Long Li³ · Wei Li¹ · Junfang Xian¹

Published online: 2 July 2020

© Springer-Verlag GmbH Germany, part of Springer Nature 2020

Correction to: *Neuroradiology* (2020)

<https://doi.org/10.1007/s00234-020-02471-3>

The above article was published online with incorrect Fig. 1. The correct Fig. 1 is presented below.

Publisher's note Springer Nature remains neutral with regard to jurisdictional claims in published maps and institutional affiliations.



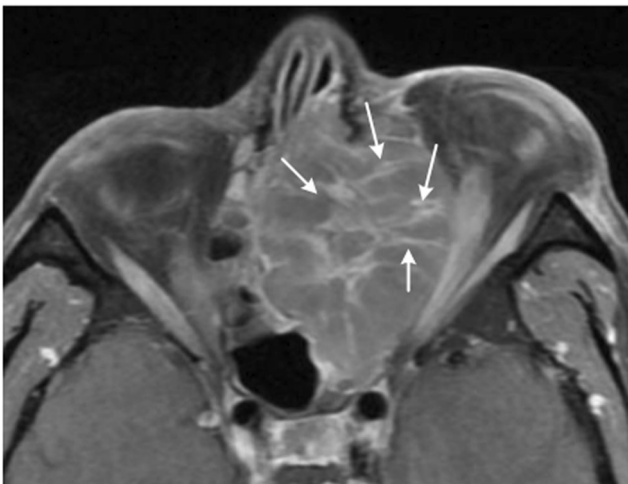

Fig. 1 An example for the septal enhancement pattern. Axial delayed contrast T1WI shows marked enhanced striations (arrows) within mild enhanced solid components of the tumor

The online version of the original article can be found at <https://doi.org/10.1007/s00234-020-02471-3>

✉ Junfang Xian
cjr.xianjunfang@vip.163.com

¹ Department of Radiology, Beijing Tongren Hospital, Capital Medical University, Beijing 100730, China

² Department of Radiology, Third Affiliated Hospital of Soochow University, Changzhou, Jiangsu, China

³ Department of Radiology, Xianghe People's Hospital, Langfang, Hebei, China