CASE REPORT

Open Access

Salmonella Durban meningitis: case report and genomics study



Christelle Nanga Diasi^{1,2}, Pieter-Jan Ceyssens³, Alexandra Vodolazkaia⁴, Marina Mukovnikova⁴, Sarah Dorval^{1,5}, Olivia Bauraind^{1,6} and Wesley Mattheus^{3*}

Abstract

Background Bacterial meningitis caused by non-typhoid *Salmonella* can be a fatal condition which is more common in low and middle-income countries.

Case presentation We report the case of a *Salmonella* meningitis in a Belgian six-month old male infant. The first clinical examination was reassuring, but after a few hours, his general state deteriorated. A blood test and a lumbar puncture were therefore performed. The cerebrospinal fluid analysis was compatible with a bacterial meningitis which was later identified by the NRC (National Reference Center) as *Salmonella enterica* serovar Durban.

Conclusions In this paper, we present the clinical presentation, genomic typing, and probable sources of infection for an unusually rare serovar of *Salmonella*. Through an extended genomic analysis, we established its relationship to historical cases with links to Guinea.

Keywords Meningitis, Non-typhoid Salmonella, Paediatrics, Bacterial infection, Salmonella Durban

Background

Salmonellae are gram-negative bacilli belonging to the *Enterobacteriaceae* family. The most recent classification of *Salmonella* includes two species: *Salmonella enterica* and *Salmonella bongori* of which over 2500 different serovars have been identified based on somatic antigenic factors O, flagellar H and capsular Vi as explained by the

*Correspondence:

Wesley.Mattheus@sciensano.be

⁵ Pediatric Infectious Disease, Clinique MontLégia,, CHC, Liège, Belgium⁶ Department of Pediatric Gastroenterology, Clinique MontLégia, CHC,

Liège, Belgium

World Health Organization (WHO) Collaborating Centre for Reference and Research on *Salmonella* [1].

Salmonellosis is a global public health problem; it is an infection acquired orally, causing usually a mild gastrointestinal infection, and which rarely requires an antibiotic treatment [2]. However, between 1 to 5.7% of patients may develop bacteremia, which is mostly benign, although osteoarticular or meningeal secondary involvement may occur [3]. Invasive infection occurs due to the distortion of local enteric immunity and is particularly seen in the young and the elderly or in individuals with predisposing conditions, particularly in immunosuppressed patients.

In high-income countries, *Salmonella* meningitis represents less than 1% of cases of bacterial meningitis confirmed in infants and children [4]. In contrast, the incidence reported in low and middle-income countries can reach up to 13% [5]. It has very rapid clinical deterioration and clinical manifestations which cannot be distinguished from any other bacterial meningitis. It is associated with a high incidence of complications,



© The Author(s) 2023. **Open Access** This article is licensed under a Creative Commons Attribution 4.0 International License, which permits use, sharing, adaptation, distribution and reproduction in any medium or format, as long as you give appropriate credit to the original author(s) and the source, provide a link to the Creative Commons licence, and indicate if changes were made. The images or other third party material in this article are included in the article's Creative Commons licence, unless indicated otherwise in a credit line to the material. If material is not included in the article's Creative Commons licence and your intended use is not permitted by statutory regulation or exceeds the permitted use, you will need to obtain permission directly from the copyright holder. To view a copy of this licence, visit http://creativecommons.org/licenses/by/4.0/. The Creative Commons Public Domain Dedication waiver (http://creativecommons.org/lublicdomain/zero/1.0/) applies to the data made available in this article, unless otherwise stated in a credit line to the data.

Wesley Mattheus

¹ Department of Pediatrics, CHC, Clinique MontLégia, Liège, Belgium

² University of Liège (ULiège), 5Th Master in Pediatrics, Liège, Belgium ³ Bacterial Diseases Division, Communicable and Infectious Diseases,

National Reference Centre for Salmonella and Shigella, Scientific Institute of Public Health, Wytsmanstreet 14, B-1050 Brussels, Belgium

⁴ National Reference Centre for Salmonella and Shigella, Laboratory of Medical Microbiology, Communicable and Infectious Diseases, Scientific Institute of Public Health, Wytsmanstreet 14, B-1050 Brussels, Belgium

neurological disorders, high mortality, and a high percentage of relapses [6]. The prognosis is poor, especially, due to complications inherent to the infection, so early diagnosis is crucial to achieve a favorable outcome.

In Belgium, the surveillance of human salmonellosis relies on the voluntary submission of human *Salmonella* isolates to the National Reference Center (NRC). This center facilitates national epidemiological monitoring of human *Salmonella* infections, identifying outbreaks and tracking long-term spatial and temporal trends. This paper aims to firstly present the clinical case of an infant with recurrent Salmonellosis and meningitis caused by a *Salmonella* serovar Durban, secondly to describe the genomics analysis of this isolate and finally to discuss the possible source of infection.

Case presentation

A 6-month-old patient was admitted in the pediatric emergency Department of CHC MontLégia Hospital (Liège, Belgium) with symptoms of fever and vomiting. The mother described a clinical picture with coughing and a runny nose. Medical history revealed that the patient, who was born in Belgium, had no previous serious infection and was vaccinated following the national scheme [7]. Two weeks prior to the emergency consultation, the patient was hospitalized in another pediatric hospital, also for fever and vomiting, which lead to intravenous rehydration for 72 h. During this time, a stool analysis came back positive for *S. enterica* serovar Durban so an oral antibiotic treatment was started with amoxicillin for seven days. When the patient arrived at our hospital, he was admitted with a stable overall condition, exhibiting no fever and showing normal vital sign ranges.

The physical examination was normal and included no depressed anterior fontanelle tone and no altered state of consciousness. The preclinical explorations are detailed in Table 1.

Blood count, complete biochemical analysis, acutephase proteins determination, and blood culture were taken. Laboratory findings showed increased inflammatory markers (platelets and CRP). Electrolytes, glucose, creatinine, liver enzymes, and bilirubin were within normal ranges.

Because there were increased inflammatory markers without any explanation, the patient was kept on a close clinical watch with monitoring.

During this time, his clinical state deteriorated with a decreased level of activity and the presence of meningeal signs such as neck stiffness. Due to this evolution, a lumbar puncture for cellular and microbiological study was quickly performed to exclude meningitis. The lumbar puncture results are shown in Table 2 and confirm the bacterial meningitis diagnosis.

Due to the clinical deterioration, an empirical antibiotic treatment with intravenous cefotaxime was quickly initiated at a dose of 200 mg/kg/day and the patient was admitted in the pediatric intensive care unit. The blood cultures collected at admission yielded negative results.

Both CSF and stool cultures came back positive for *Salmonella* (group O9) after 24 h of incubation. The

PARACLINICAL		RESULTS	UNITS	RANGE
Hemogram	Hemoglobin	11,7	g/dL	10,4–12,5
	Hematocrit	34,7%	%	30,5-36,4
	Platelets	582	× 10 ³ /mm ³	185-399
	Leucocytes	24,180	×10 ³ /mm ³	7,70–13,10
	Neutrophils	17,26	×10 ³ /mm ³	2,50–6,4
	Lymphocytes	5,710	×10 ³ /mm ³	2,30–5,50
Biochemistry	C reactive protein	178,4	mg/L	<5
	Glycemia	131	mg/dL	60-100
	Urea	32,7	mg/dL	11–36
	Creatinine	0,32	mg/dL	0,20–0,40
	Glomerular Filtration Rate	87,2	mL/min/1,73 m ²	>60
	Sodium	140	mmol/L	139–146
	Potassium	4,2	mmol/L	4,1-5,3
	Chloride	103	mmol/L	100-111
Veinous Blood Gas		Normal		
Chest X Ray		Normal		
Abdominal Ultrasound		Normal		

Table 1 Paraclinical results at admission

Color		Trouble		
		RESULTS	UNITS	RANGE
Biochemistry	Proteins	2,349	g/L	0,100-0,450
	Glucose	<4	mg/dL	60-80
	Lactic acid	10.880	mmol/L	1,1–2,8
Cell counts	Red cells counts	110	mm ³	0-4
	White cells counts	6 406/mm3	mm ³	0–5
	Neutrophils	76	%	
	Lymphocytes	6	%	
PCRTest for Escherichia coli K1, Haem, monocytogenes, Neisseria meningitis, Streptococcus pneumoniae, Human al Human alphaherpesvirus 1, Human al alphaherpesvirus 6, Human parechovii 3, Cryptococcus neoformans/gattii [8]	ophilus influenzae, Listeria Streptococcus agalactiae, phaherpesvirus 5, Enterovirus, ohaherpesvirus 2, Human rus, Human alphaherpesvirus	Negative		
Microbial culture		Positive for Salmonella (D group)		

Diasi et al. BMC Infectious Diseases (2023) 23:338

isolated strain was sent for classification and further analysis to the NRC for *Salmonella*.

The strain was typed as *S. enterica* serovar Durban and it showed sensitivity to all types of antibiotics tested (amoxicillin, azithromycin, cefotaxime, ceftazidime, ciprofloxacin, colistin, ertapeneme, gentamicin, meropenem and trimethoprim).

This type of serovar is rarely seen in Belgium (0 - 6 cases annually in the period 2014 - 2021) and in the EU/ EEA (11-33 cases annually in the period 2014-2020) [9].

The CSF and stool isolateswere investigated for genetic relatedness by whole genome sequencing and confirmed to be genetically indistinguishable (0 allele differences, cgMLST scheme Enterobase, https://enterobase.warwi ck.ac.uk/). The screening of the genome of the isolate of the patient for antibiotic resistance markers confirmed the phenotypic results and indicated the isolate as susceptible for all known resistances [10, 11]. Further, genetic comparison with all other *S. enterica* serovar Durban cases isolated in Belgium during the period 2014 - 2021 (N=22, Table 3) revealed a tight cluster with 8 other isolated cases (0 – 6 allele differences) (Fig. 1). Screening of the parents for *Salmonella* carriage resulted in a fecal sample of the father positive for *S. enterica*

serovar Durban, which was also genetically indistinguishable (by cgMLST) from the case isolates.

Because of the very rare clinical presentation, an immunologic workup was done to rule out an immunodeficiency. Considering the patient's age, the results were within the normal range (Table 4).

A supplementary examination was conducted using an EEG, which revealed normal brain activity during wakefulness. Further exploration through an MRI showed a purulent suffusion in the lateral ventricles consistent with clinical finding of acute meningitis and pyogenic ventriculitis. The images showed no brain abscess or extra-axial empyema (Fig. 2). The microbiological monitoring was done with daily stool cultures which came back negative after 4 days of intravenous treatment. The clinical evolution of the patient throughout hospitalization was good and he was discharged after 28 days of intravenous antibiotic therapy through the use of cefotaxime. A month later, cerebral MRI showed a persistent frontal purulent suffusion of a diameter of 5 mm but still no brain abscess or extra-axial empyema. The patient was scheduled for follow-up MRI and regular visits to pediatric consultations to assess the neurological development of the patient. The follow up cerebral MRI showed a progressive

Table 3 Historical *S. enterica* serovar Durban cases isolated in Belgium during the period 2014 – 2021. (UNK=unknown, Y=yes, N=no)

Sample Id	Isolation year	Patient Age	Specimen	Clinical Info	Travel	Country
S14BD00872	2014	1	Blood	Septicemia	Y	Guinea
S14BD03902	2014	UNK	Faeces	UNK	UNK	
S15BD03255	2015	11	Faeces	Gastroenteritis	Ν	
S15BD04152	2015	6	Faeces	Gastroenteritis	Ν	
S15BD05605	2015	19	Faeces	Gastroenteritis	Ν	
S15BD10068	2015	30	Faeces	UNK	Ν	
S15BD10166	2015	67	Faeces	UNK	Ν	
S16BD05097	2016	2	Blood	Gastroenteritis	Ν	
S16BD06646	2016	9	Faeces	Malaria + Gastroenteritis	Y	Guinea
S17BD05858	2017	2	Faeces	UNK	Ν	
S17BD07615	2017	0	Faeces	UNK	Ν	
S18BD06055	2018	1	Faeces	UNK	Ν	
S18BD08552	2018	24	Faeces	UNK	Ν	
S19BD02073	2019	2	Faeces	UNK	UNK	
S19BD06302	2019	1	Faeces	UNK	Ν	
S19BD06559	2019	1	Blood	cervical adenopathy	Y	Guinea
S19BD06638	2019	3	Faeces	UNK	UNK	
S19BD08525	2019	0	Faeces	bronchitis	UNK	
S19BD09248	2019	0	Faeces	UNK	UNK	
S21BD04961	2021	2	Faeces	UNK	Y	Guinea
S21BD05077	2021	5	Faeces	UNK	UNK	
S21BD05152	2021	57	Faeces	UNK	UNK	
S22BD02061	2022	41	Faeces	Carrier	Ν	

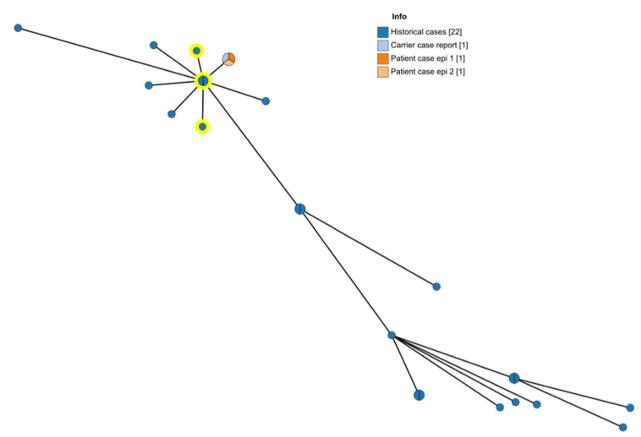

Fig. 1 Minimum Spanning Tree using cgMLST data (EnteroBase scheme, https://enterobase.warwick.ac.uk/) of *S. enterica* serovar Durban of this case report and historical cases isolated from patients in Belgium between 2014 and 2021. Each node represents an isolate, with allelic differences indicated as branch length. Isolates with travel history to Guinea are highlighted in yellow. (epi = disease episode)

	RESULTS	UNITS	RANGE
CD3	58	%	51,8-74,2
	2802	/mm ³	2284–4476
CD4	39	%	34,9–53,1
	1884	/mm ³	1523–3472
CD8	17	%	12,8–27,1
	821	/mm ³	524-1583
CD4/CD8 ratio	2,3	ratio	1,5–3,8
CD19	36	%	17–37,2
	1739	/mm ³	776–2238
CD16 CD56	4	%	4-15,1
	193	/mm ³	230-801
Total proteins	64,4	g/L	44–76
lgG	8,37	g/L	2,20–9
IgA	0,76	g/L	0,08–0,80
lgM	0,90	g/L	0,35–1,25
Complement C3	1,92	g/L	0,70-1,40
Complement C4	0,28	g/L	0,12–0,36
CH50	> 95	U/mL	41,7–95,1

Table 4 Immunologic blood test

reduction of the frontal purulent material. Till date, the patient shows no neurological sequelae.

Discussion and conclusions

Salmonella targets the gastrointestinal tract and, for immunocompetent patients, is eliminated by the immune response. However, children have an immature immune system and are more likely to develop complications like meningitis as described in our case.

When a *Salmonella* infection is suspected or found, it is important to send the *Salmonella* isolates to the NRC so they can confirm the identification and serotype by agglutination tests. There are numerous *Salmonella* serotypes and the most frequently associated with meningitis are *Salmonella* serovar Typhimurium (75–88%), followed by *Salmonella* serovar Enteritidis (8–16%) and less frequently *Salmonella* serovar Typhi (1–4%) [12–14]. Other serovar very rarely cause meningitis.

The patient presented in this case first developed a rather mild episode of salmonellosis with gastrointestinal symptoms. This initially appeared to be successfully treated by antibiotics (amoxicillin), yet one month later,

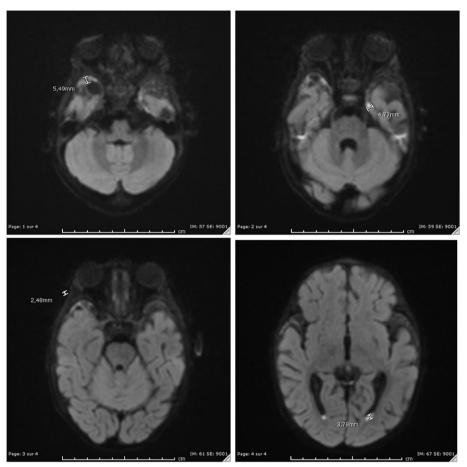

Fig. 2 Brain magnetic resonance imaging showing purulent suffusion on day 2 during the first admission

the patient had a relapse with a more severe clinical presentation of bacterial meningitis.

The isolates of both infectious episodes were further typed by the NRC and confirmed to be *S. enterica* serovar Durban and were genetically indistinguishable. Further genetic comparison with historical *S. enterica* serovar Durban cases isolated in Belgium revealed a tight cluster with 8 other isolates.

Epidemiological investigations revealed that no family members had a history of fever or diarrhea. The mother reported no pets or contact with farm animals. The family is originally from Guinea but have not travelled there for part two years, neither had contact with people who had recently travelled. It is interesting to note that 4/8 related historical Belgian cases of *S. enterica* serovar Durban reported recent travel to Guinea at their time of illness. It is also known that *Salmonella* can cause chronic infections which could persist for years, and although infected individuals are highly contagious, they are typically asymptomatic, making the identification of carriers very difficult. The situation is further complicated by the fact that approximately 1 out of 4 carriers experience no clinical manifestations during the acute phase of the disease [15]. Carrier identification is not automatically done for the reason that it could require multiple stool samples because of the intermittent shedding over a long period of time which would be difficult to achieve.

Finding a link with Guinea in our patient and in light of our investigations, a fecal culture was collected from his parents which turned out positive with a genetically indistinguishable *S. enterica* serovar Durban strain from the father. The parents being totally asymptomatic as previously stated, transmission from the healthy father as carrier seems therefore the most plausible route of infection.

We described a case of *Salmonella* infection in an immunocompetent patient living in an industrialized country. The infant developed meningitis as complication of systemic infection probably due to his young age.

According to our experience, an early diagnosis based on recognition of acute neurological signs and laboratory findings associated to a prompt and appropriate antibiotic therapy for at least four to six weeks can improve the outcome of the patient and reduce the risk of neurological sequelae.

In our case, further typing and WGS comparison of the strain hinted at the epidemiological link. We investigated the origin of the family which led to the confirmation of the carrier state of one of the parents. This highlights the added value of enhanced molecular surveillance to investigate the possible source of infection and might help in investigation of outbreaks.

Acknowledgements

We would like to thank all the technicians of the National Reference Center for *Salmonella* and *Shigella*, for their expertise in serotyping by slide agglutination and their participation to this analysis. Gene sequencing of the Belgian strains was performed at the Platform Biotechnology and Molecular Biology at Sciensano.

Authors' contributions

The authors confirm contribution to the paper as follows. Experiment and data analysis: WM. Redaction manuscript: CN, WM, PJC, AV, MM, SD, OB. The author(s) read and approved the final manuscript.

Funding

The authors received no specific funding for this work, but the Belgian reference center for *Salmonella* is partially supported by the Belgian Ministry of Social Affairs through a fund within the Health Insurance SystemAuthors' contributions.

Availability of data and materials

All relevant data are in the paper

Declarations

Ethics approval and consent to participate Not applicable.

Consent for publication

Written informed consent was obtained from the legal representatives of the patient for the publication of any potentially identifiable images or data included in this article.

Competing interests

The authors declare no competing interests.

Received: 17 February 2023 Accepted: 5 May 2023 Published online: 20 May 2023

References

- Salmonella (non-typhoidal) World Health Organization (WHO). https:// www.who.int/news-room/fact-sheets/detail/Salmonella-(non-typhoidal). Accessed 15 Jan 2023
- LeMinor L, Popoff MY. Request for an opinion. Designation of Salmonella enterica sp. nov., nom. rev., as the type and only species of the genus Salmonella. Int J Syst Bacteriol. 1987;37:465–8.
- Van Meervenne E, Botteldoorn N, Lokietek S, Vatlet M, Cupa A, Naranjo M, et al. Turtle-associated Salmonella septicaemia and menin- gitis in a 2-month-old baby. J Med Microbiol. 2009;58(Pt 10):1379–81. https://doi. org/10.1099/jmm.0.012146-0.
- Price EH, de Louvois J, Workman MR. Antibiotics for Sal- monella meningitis in children. J Antimicrob Chemother. 2000;46:653–5.
- Molyneux EM, Walsh AL, Forsyth H, Tembo M, Mwenechanya J, Kayira K, Bwanaisa L, Njobvu A, Rogerson S, Malenga G. Dexamethasone treatment in childhood bacterial meningitis in Malawi: a randomised

controlled trial. Lancet. 2002;360(9328):211-8. https://doi.org/10.1016/ s0140-6736(02)09458-8. (PMID: 12133656).

- Owusu-Ofori A, Scheld WM. Treatment of Salmonella meningitis: two case reports and a review of the literature. Int J Infect Dis. 2003;7(1):53–60. https://doi.org/10.1016/s1201-9712(03)90043-9. (PMID: 12718811).
- Belgium : Recommended vaccinations. https://vaccine-schedule.ecdc. europa.eu/Scheduler/ByCountry?SelectedCountryId=269&IncludeChi IdAgeGroup=true&IncludeAdultAgeGroup=true&SelectedVersionId=46. Accessed 15 Jan 2023
- 8. https://enterobase.warwick.ac.uk/
- European Centre for Disease Prevention and Control (ECDC). Surveillance Atlas of Infectious Diseases. Stockholm: ECDC; 2020. Available from: http://atlas.ecdc.europa.eu/public/
- Zankari E. Comparison of the Web Tools ARG-ANNOT and ResFinder for. Antimicrob Agents Chemother. 2014;58(8):4986.
- Jjherry NL, Horan KA, Ballard SA, et al. An ISO-certified genomics workflow for identification and surveillance of antimicrobial resistance. Nat Commun. 2023;14:60. https://doi.org/10.1038/s41467-022-35713-4.
- Wu HM, Huang WY, Lee ML, et al. Clinical features, acute complications, and outcome of *Salmonella* meningitis in children under one year of age in Taiwan. BMC Infect Dis. 2011;11:30.
- Truong TN, McGilvery TN, Goldson TM, Forjuoh SN. Nontypical Salmonella meningitis in an infant. Proc (Bayl Univ Med Cent). 2018;31(3):367–9.
- Bay C, Jofré M, Kuzmanic D, Aguirre C, Gutiérrez V. Meningitis por Salmonella Enteritidis en un lactante. Comunicación de un caso y revisión de la literatura [Salmonella Enteritidis meningitis in an infant. Case report and literature review]. Rev Chilena Infectol. 2020;37(4):470–6.
- Parry CM, Hien TT, Dougan G, White NJ, Farrar JJ. Typhoid fever. N Engl J Med. 2002;347:1770–82.

Publisher's Note

Springer Nature remains neutral with regard to jurisdictional claims in published maps and institutional affiliations.

Ready to submit your research? Choose BMC and benefit from:

- fast, convenient online submission
- thorough peer review by experienced researchers in your field
- rapid publication on acceptance
- support for research data, including large and complex data types
- gold Open Access which fosters wider collaboration and increased citations
- maximum visibility for your research: over 100M website views per year

At BMC, research is always in progress.

Learn more biomedcentral.com/submissions

